Giant cell tumor of bone: current review of morphological, clinical, radiological, and therapeutic characteristics

Kemiğin dev hücreli tümörü: Morfolojik, klinik, radyolojik ve tedavi özelliklerinin gözden geçirilmesi

Georgi P. Georgiev¹, Svetoslav Slavchev¹, Iva N. Dimitrova², Boycho Landzhov³

ABSTRACT

Giant cell tumor of bone accounts for about 5% of all primary bone tumors in adults and is still one of the most obscure and intensively examined tumors of bone. This largely results from the lack of uniform clinical, radiographic, histological or morphological aspects that allow prediction of recurrence. Classified by the World Health Organization as "an aggressive, potentially malignant lesion", the giant cell tumor of bone could give lung metastases, could undergo malignant degeneration or could have multicentric localization. It usually develops in long bones but can also occur in unusual locations. The common presenting symptom is increasing pain at the tumor site. Standard treatment ranges from curettage to wide resection, with reports of varying oncological and functional results. The recurrence rate is high during the first 2-3 years after surgery regardless of pre-operative tumor stage. Herein, we discuss the morphological, clinical, radiological, and therapeutic characteristics of this pathologic entity as well as its differential diagnosis. J Clin Exp Invest 2014; 5 (3): 475-485

Key words: Giant cell tumor of bone, diagnosis, treatment, review.

INTRODUCTION

Giant cell tumor of bone (GCTB) is usually a benign bone tumor with a high rate of recurrence and possibility of "benign" pulmonary metastases or transformation in a malignant blastoma [1-4]. Numerous terms including myeloid sarcoma, tumor of myeloplaxus, osteoblastoclastoma, and osteoclastoma have been used to depict this tumor [5,6]. It accounts for about 5% of all primary bone tumors in adults and predominantly occurs in the third and

ÖZET

Kemiğin dev hücreli tümörü erişkinlerdeki tüm primer kemik tümörlerinin %5'ini oluşturur ve kemik tümörlerinin en güç ve yoğun araştırılanıdır. Bu durum büyük ölçüde tekrarları öngörmeye izin veren tek tip klinik, radyografik, histolojik ve morfolojik özelliklerinin olmayışı nedeniyledir. Dünya Sağlık Örgütü tarafından agresif potansiyeli olan malign bir lezyon olarak sınıflandırılan kemiğin dev hücreli tümörü akciğere metastaz yapar ve malign dejenerasyon veya çok merkezli lokalizasyon gösterir. Tümör genellikle uzun kemiklerde oluşur, ancak alışılmadık lokalizasyonlarda da olabilir. Yaygın semptomu tümör bölgesindeki artan ağrıdır. Standart tedavi küretajdan geniş rezeksiyona kadar değişir ve değişik onkolojik ve fonksiyonel sonuçlar doğurur. Tümör evresine bakılmaksızın, cerrahiyi takip eden ilk 2-3 yılda tekrarlama riski yüksektir. Bu yazıda bu patolojik teşekkülün morfolojik, klinik, radyolojik ve tedavi özellikleri ile ayırıcı tanısı tartışılmıştır.

Anahtar kelimeler: Kemiğin dev hücreli tümörü, tanı, tedavi, derleme

fourth decade of life with a slight predilection for females [2,7,8]. GCTB is described as a locally invasive tumor that arises close to a joint in a mature bone [2,9]. It usually affects the meta-epiphyseal region of long bones, preferably the bones around the knee joint, the distal radius, and the proximal humerus [1-4,10]. The definitive treatment of GCTB varies from intralesional curettage with or without different adjuvants followed by bone grafting and/or bone cement packing to wide resection which could compromise limb function [1-4,10].

¹ University Hospital of Orthopaedics "Prof. B. Boychev", Medical University, Sofia, Bulgaria
² Department of Cardiology, University Hospital St. Ekaterina, Medical University, Sofia, Bulgaria
³ Department of Anatomy, Histology and Embryology, Medical University, Sofia, Bulgaria

Correspondence: Georgi P. Georgiev,

University Hospital of Orthopaedics, Medical University, Sofia, Bulgaria Email: georgievgp@yahoo.com Received: 06.07.2014, Accepted: 18.09.2014 Copyright © JCEI / Journal of Clinical and Experimental Investigations 2014, All rights reserved 476

In this report, we review the pathologic features, clinical manifestations, radiological appearance, different forms of GCTB, and the treatment of this lesion.

PATHOLOGICAL FEATURES

Gross findings

GCTB has a variable gross appearance. It usually presents as a large lesion eccentrically located in the epiphysis, extending toward the articular cartilage and toward the metaphysis [7,11]. GCTB is usually meaty, soft, purple-red to brown, and may be uniform or variegated in gross appearance, with small, squishy yellow necrotic foci or extensive areas of cystic change [7,11]. Soft-tissue extensions are not uncommon and appear as a well-defined mass with peripheral calcification [7].

Microscopic findings

In the current literature, GCTB is described as a predominantly osteoclastogenic stromal cell tumor of mesenchymal origin [12]. It is composed of large multinucleated osteoclast-like giant cells distributed amongst mononuclear spindle-like stromal cells and other monocytes (Figure 1) [12-14].

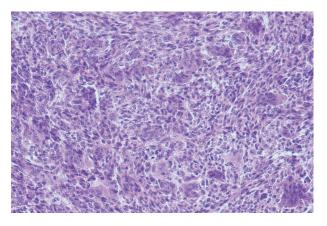

Figure 1. Photomicrograph demonstrating multinucleated giant cells, spindle cells and mononuclear monocyte cells.

The multinucleated giant cells which mimic osteoclasts are principally responsible for the extensive bone resorption that is characteristic of GCTB [14]. Their size is about 60 μ m and they contain from 20-30 to 100 or more nuclei located centrally. They react positively with tartrate-resistant acid phosphatase, cathepsin K, carbonic anhydrase II, α -naphthyl esterase enzymes, different matrix metalloproteinases, and with a number of receptors such as receptor activator of nuclear factor kappa-B (RANK), calcitonin receptor, $\alpha\nu\beta3$ integrin, which are characteristic of osteoclasts [14-17]. On electron microscopy these cells are described as multi-nucleated, osteoclast-like giant cells [18-20]. In the past, particularly in British literature GCTB was called osteoclastoma due to the abundance of these cells.

The spindle-like stromal cells are the main neoplastic component of GCTB and have been shown to express and secrete a variety of chemotactic factors to enlist pathologic components [12,14,21]. They play an important role in the formation of giant multinucleated cells [7,8,14,17]. The spindle-like stromal cells have great potential to proliferate, produce collagen type-I and II, alkaline phosphatase, matrix metalloproteinases and they have receptors for parathyroid hormone. Spindle-like stromal cells secrete macrophage colony stimulating factor (M-CSF), interferon gamma (IFN-gamma), and tumor necrosis factor alpha (TNF- α), which have chemotactic, differentiation-inducing and activating effects on mononuclear monocyte cells and are essential for the differentiation of osteoclasts [8,13,22,23]. Spindle-like stromal cells also have receptor activator of nuclear factor kappa-B ligand (RANKL) which plays an important role in osteoclastogenesis. At the ultrastructural level, spindle-shaped mononuclear cells resemble fibroblasts [18-20].

The monocyte cells are considered to be either reactive macrophages or osteoclast precursors [12,14]. They express monocyte-macrophage markers such as tartrate-sensitive acid phosphatase, α -naphthyl esterase, and react with monoclonal antibodies to CD11a, CD13, CD18, and CD68, suggesting that these cells have monocyte-macrophage origin [7,8,17,24]. Khurana and McCarthy [17] reported that the giant multinucleated cells are formed by the fusion of these cells, but not from the spindle-like stromal cells. Polygonal mononuclear cells are similar to macrophages, in regard to their ultrastructural characteristics [18-20].

Many authors have attempted to grade these tumors histologically but no grading system has proved to be of prognostic significance in terms of recurrence rates or occurrence of metastases [25-27]. Pulmonary metastases in GCTB histologically do not differ from the bone lesion [17].

The pathologic differential diagnosis of the GCTB includes aneurysmal bone cyst, benign fibrous histiocytoma, foreign body reaction, chondroblastoma, giant-cell-rich osteosarcoma, osteo-

blastoma, and brown tumor of hyperparathyroidism [7,28].

Clinical manifestations

The main clinical symptoms are non-specific and include pain of variable severity, local swelling, tenderness of the affected area, and limited range of motion of the adjacent joint [1,7,8,17,28]. The duration of symptoms varies from two to six months. Rarely, a pathologic fracture may be the first symptom [1,7,8,17,28]. Neurologic symptoms may be associated with spinal lesions [7].

RADIOLOGICAL APPEARANCE

The most important feature that often strongly suggests the diagnosis of GCTB is the location of the lesion [29,30]. Commonly, this tumor affects the distal femur (27%), followed by the proximal tibia (21%) [1-4,10]. Other locations reported in the literature are the distal radius (8%), the sacrum (6%), and the proximal humerus (5%) [31-33]. Rarely, GCTB could involve the proximal femur, the vertebra, the distal tibia, the proximal fibula, the hand, and the foot [34-36]. Extremely rarely, this tumor could affect the greater trochanter [30].

On radiographs, GCTB typically presents as a lucent lesion without matrix calcifications growing often, but not exclusively, eccentrically in the epimetaphyseal region of the bone, generally in a skeletally mature patient [1,2,7,8,10]. In indolent and static tumors, the margins of the lesion are well-defined, without sclerosis changes. In aggressive cases, margins are poorly demarcated and the cortex may be thinned, distended, or destroyed with soft tissue extension, but a periosteal reaction is generally lacking [7,8,10]. Marginal sclerosis may be present in old or inactive lesions, and peripheral ossification around a soft tissue recurrence or a lung metastasis [28]. Complete or incomplete pathologic fracture after bony destruction could also be detected [37].

Campanacci et al. [38] classified GCTB in three grades: grade 1 - a static form with minimal involvement of the cortex, grade 2 in which the cortex is thinned and expanded, and grade 3 in which the lesion penetrates the cortex and has a soft tissue component.

The radiographic differential diagnosis of GCTB includes juvenile solitary or aneurysmal bone cysts, chondroblastoma, chondromyxoid fibroma, giant-cell reparative granuloma, nonossifying fibroma, eosinophylic granuloma, high-grade central osteo-sarcoma [7,8].

As with any suspicious bone lesion, full staging with MRI and CT should be undertaken [7,39]. CT is useful in the evaluation of the cortical bone and could clearly present thinning of the cortex, pathologic fracture, periosteal reaction, and absence of matrix mineralization [8,37]. In cases of cortical destruction and soft-tissue tumor extension, MRI is superior to CT in delineation of GCTB [7,8]. The tumor appears with a nonhomogenous signal on MRI: low in T1-weighted images and high in T2-weighted images [28]. Moreover, MRI could also present fluidfluid levels typical for the aneurysmal bone cyst, thus helping in distinguishing the aneurysmal bone cyst from the GCTB [7]. Bone scintigraphy could also be used for the evaluation of giant cell tumor of bone [40, 41]. However this imaging modality is not specific and it is only helpful in evaluating patients with multicentric or metastatic GCTB [42].

Malignant GCTB

Malignant GCTB is rare and is divided into primary and secondary [7,43]. Primary malignant GCTB is the rarest (about 1-3 % of all cases of GCTB) and has cells characteristic of a sarcomatous process located in areas of typical benign GCTB [7,32,43]. Secondary malignant GCTB is present in 5-10 % of cases and is described as a metachronous highly differentiated sarcoma that is superimposed on a primary histologically benign GCTB after surgery or radiotherapy [7,9,32,43]. The clinical features of primary and secondary malignant GCTBs are similar to those of a benign lesion; the primary is virtually indistinguishable by radiography while the secondary has a much more malignant radiographic appearance but sometimes it too is indistinguishable from a benign lesion [43]. It is believed that secondary malignant GCTB has two types with different etiology - post-surgical and radiation-induced although they cannot be distinguished from each other either radiographically or histologically [43]. Primary malignant GCTB must be distinguished from an osteosarcoma rich in giant cells. Differentiating these two tumors is sometimes difficult, with limited application in clinical practice. More importantly, they are both difficult to be differentiated from a benign GCTB. The diagnosis of primary malignant GCTB is difficult, because it contains benign areas and therefore biopsies may not detect malignancy of the tumor in the beginning [43-45]. Sakkers et al. [45] propose a theory regarding the malignant transformation of a GCTB treated with curettage and autograft and they assume that reparative proliferative changes that occur in the bone graft could serve as a nidus for the formation of a malignant

tumor. In the literature there are cases in which sarcomatous degeneration happened even 25 years after primary surgery of GCTB [46].

Benign metastasizing GCTB

Benign metastatic GCTB represents 1% to 3% of all GCTB and 6% of the recurrences [47-49]. Its biological behavior is unpredictable [50,51]. The most frequent benign GCTB metastases are in the lung but although extremely rare, metastases have been described in lymph nodes and even in the scalp [50]. In those cases, the metastases were histologically identical to those of the bone lesion [47]. "Benign" lung metastases (single or multiple) were divided into three groups: (1) fixed or ones that show spontaneous regression, (2) with slow growth, and (3) with rapid growth [51]. Disappearance of metastases after biopsy has also been reported in the literature [52]. Some authors believe that such metastases are due to secondary emboli in a peripheral vascular lesion and that they should be accepted as implantable in the lung but not as true metastases [53,54]. Others, however, have found no relationship between the incidence of tumor emboli in these vessels and pulmonary metastases [55,56]. Rock et al. [57], Maloney et al. [56], Prosser et al. [48] have suggested that metastases occur more frequently in cases of aggressive lesions with soft tissue components and after of one or more recurrences. Tubbs et al. [58] noted that lesions of the distal radius more frequently produce lung metastases.

Any authors indicate elevated MMPs, higher expression of p53 protein and over expressed C-

myc oncogene in metastatic GCTB [59,60]. Lung metastases often occur two or three years after the treatment of the primary lesions [47,61]. Sometimes they are present at the time of detection of the bone lesion. Therefore, it is necessary to obtain chest radiographs before primary surgery and during the follow-up. Lung metastases could show peripheral ossification on radiographs but in general they have nonspecific imaging characteristics [7]. The presence of lung metastases in GCTB does not necessarily mean a poor prognosis [53,56].

Multicentric GCTB

The multicentric form of GCTB represents about 1 % of all cases (Figure 2a-d) [62-64]. There are different theories about the mechanism of GCTB that affects multiple locations: contiguous spread, iatrogenic dissemination, benign metastasis, malignant transformation, and de novo formation [65]. Lesions may occur simultaneously or with an interval of more than a decade [63]. Hoch et al. [63] present the most frequent localizations: around the knee, followed by the proximal humerus and the distal radius. Dhillon and Prasad [65] reported that multicentric GCTB often affects bones of the hand and the foot, and it is more often located in the meta-diaphysis of the long bone than solitary lesions and that it has a higher incidence in females and in subjects with incomplete bone growth. Multicentric GCTB does not differ from the solitary tumor regarding its radiological, histological, and therapeutic aspects. Radiological and histological characteristics, as well as in the treatment of multicentric GCTB, are not different from that of the solitary lesions [2,66].

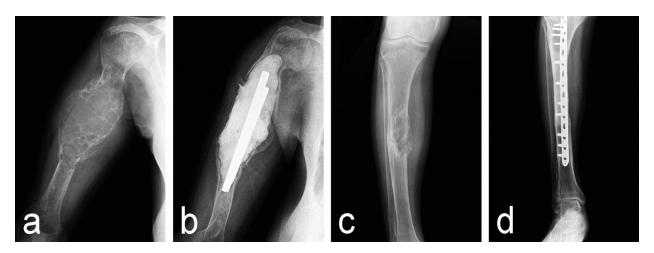

Figure 2. A case of a multicentric GCTB: **a**) preoperative antero-posterior radiograph of a diaphyseal GCTB of humerus; **b**) AP radiograph after extended intralesional curettage and cementation reinforced with Küntscher nails; **c**) preoperative AP radiograph of a diaphyseal GCTB of tibia; **d**) AP radiograph after segmental resection and structural allogenic bone grafting.

TREATMENT

GCTB is one of the most discussed bone tumors today. This result from the fact that there are no single clinical, radiographic, histological aspects that provides a reliable predictive value in terms of recurrence. Wang et al. [67] believes that the definition of the ideal method of treatment of GCTB is too subjective and varies depending on the experience and expertise of the surgeon. The recommendations regarding the treatment of GCTB were based on retrospective analysis of the non-randomized series of one or many centers. Most surgeons believe that the best treatment should provide good local control and preserve limb function, curettage being their method of choice.

CURETTAGE

The main classifications determining surgical treatment are those of Enneking [68] and Campanacci et al. [38]. Although their prognostic significance is still under discussion, they are used consistently for preoperative planning [69-71]. Many authors do not regard these staging systems as predictive of the prognosis [8,10,25,26,47,69]. However, other authors describe an increased incidence of recurrence in third grade lesions [48,72-74].

In the literature various adjuvants have been used in the treatment of GCTB after curettage but

no prospective randomized trials compare their effects. The adjuvants have been used after curettage because of their physical (cryotherapy, hyperthermia, high-pressure pulsatile lavage, high-speed dental burr, argon beam coagulation) or chemical (phenol, hydrogen peroxide, alcohol, methotrexate) effects [2,7,8,25,26,75,76]. Fracture, skin necrosis, nerve injury, and osteoarthritis have been reported as potential complications from cryotherapy and phenol application [77].

The most widely used adjuvant in the treatment of GCTB is polymethylmetacriylate (PMMA) bone cement (Figure 2b) [2,49,70,78,79]. Packing the defect with bone cement after curettage is advantageous in that it is cheap, allows immediate weight-bearing, and provides optimal radiological conditions to easily identify local recurrences by radiography, CT, and MRI [2,8,49,70,76,78,79]. The other option of filling the cavity after curettage is bone grafting. There are no prospective randomized trials to demonstrate the effect of different methods of filling the cavity [69]. The advantages of bone grafting are restoration of normal biomechanics to the joint surface, decreasing the risk of osteoarthritis, and restoration of bone stock (Figure 3a-d). The disadvantages of this method are the need of prolonged protection of the limb because of the risk of pathological fracture and the difficulty in distinguishing recurrent GCTB from graft resorption.

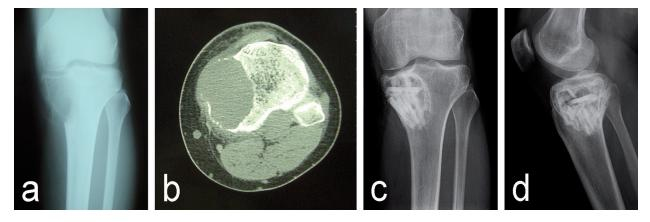

Figure 3. Preoperative AP radiograph (**a**) and CT (**b**) of a meta-epiphyseal GCTB of proximal tibia; **c**, **d**) AP and lateral radiographs after extended intralesional curettage and allografting with freeze-dried cancellous bone and cortical struts.

Although many authors believe that the use of an adjuvant lowers the risk of recurrence, other authors suggest that aggressive curettage through a large window that allows inspection of the entire lesion is the single most important factor in treatment outcome [48,75,80,81]. Algawahmed et al. [81] based on a meta-analysis of six retrospective studies have found no evidence in favor of the use of an adjuvant after curettage and high-speed burring in terms of local control of the disease.

According to some authors, a soft tissue component is not a contraindication for curettage

[2,70,78,79]. The advantage is avoiding a complex skeletal reconstruction at an early age, and the disadvantage is a higher risk of recurrence. Considering the benign nature of the lesion, the young age of the patients, and the possible complications, it is believed that resection as primary treatment should be avoided [82,83]. Resection is used in patients with significant soft tissue components and lesions with more aggressive localization.

EN-BLOC RESECTION

In cases of excessive cortical destruction, softtissue tumor extension (stage 3) with a large bone defect and destroyed joint surface, en-bloc resection is indicated. However, the main problem in the choice of surgical treatment of third stage lesions is that there is no precise definition of "large" and "excessive" destruction of the cortex and soft tissue component [2,67,69-71].

After resection, reconstruction with bone grafting or a metal prosthesis is necessary (Figure 2 c,d; Figure 4a-d). Autografts (nonvascularised or vascularised fibula) have been used in aggressive lesions at the distal radius and distal tibia with consequent arthrodesis or arthroplasty of these joints [7,8,84-87]. Resected portions of the distal femur or proximal tibia have been replaced by osteoarticular allografts or tumor prostheses [88,89]. In cases when GCTB is localized in the proximal fibula, distal ulna, and the wing of the ilium reconstruction after enbloc resection is not necessary [8]. Location in the vertebral column, the sacrum or the periacetabular region of the pelvis impedes the surgical procedure [8,90]. Preoperative transcatheter arterial embolization could reduce blood loss during surgery [8].

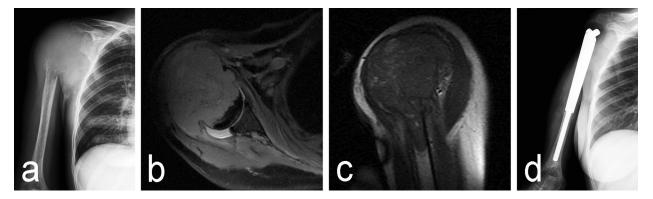

Figure 4. Preoperative AP radiograph (**a**) and MRI slices (**b**, **c**) of a GCTB of proximal humerus; **d**) AP view after wide resection and replacement of the proximal humerus with a custom-made prosthesis.

Treatment after pathological fracture

It is believed that larger lesions with more aggressive course may cause pathological fracture [67]. In the literature, 20-30% of GCTBs had a pathologic fracture at presentation [49,91].

Deheshi et al. [91] indicate that there is no difference in terms of recurrence after curettage in patients with or without a pathological fracture. Dreinhöfer et al. [92] also believe that pathological fracture is not a contraindication for curettage and PMMA. In contrast Dreinhöfer et al. [92] and Lewis et al. [93] considered pathological fractures to indicate potentially more aggressive lesions where more aggressive treatment was needed as those cases showed a higher rate of recurrence and worse functional results. Turcotte et al. [27] in a Canadian multicenter study involving 186 patients present that displaced fracture is a prognostic factor for local recurrence. In the literature, however, there is little data regarding the incidence of local recurrence in patients with and without pathological fracture [48,49,69].

Treatment of recurrences

In the literature there is no consensus on treatment of recurrences. An early diagnosis of recurrence allows repeated curettage and avoids resection and subsequent reconstruction [32, 49,94,95]. Some authors [48,96] recommend wide resection followed by reconstruction with individual prostheses. Others recommend repeated curettage and PMMA [2,82]. Balke et al. [97] studied the outcome of treatment of recurrences of GCTB and reported on implantation of 14 endoprostheses in 67 patients (21 %), which is too high a percentage for a benign lesion.

Treatment of multicentric lesions, malignant GCTB, pulmonary metastases

With respect to treatment of multicentric lesions, it should be noted that the indications for the type of surgery are the same as in the case of a solitary lesion [2,66].

The treatment of malignant GCTB includes a resection according to oncological criteria and combined with chemotherapy [8]. However, the prognosis of this tumor is not good: five years survival in 50% of cases [8,98].

Complete excision of the pulmonary metastases in most cases leads to good results, but 16% to 25% of reported cases have been described as deathly [25,26,51,53,56,99]. Radiation therapy and chemotherapy have only a limited application [52,57].

RECURRENCE

The recurrences rate of GCTB most often ranges about 12-65 % after curettage and osteoplasty [2,10,27,48,75] 12-27 % after curettage of an additional adjuvant, such as high-speed burring, hydrogen peroxide, phenol, PMMA [2,49,78] and 0-12% after en-bloc resection [2,69]. Errani et al. [69] believe that the exact frequency of recurrences after curettage is very difficult to be established. Some authors present series without recurrences, [80,100] while in others it varies from 6-8% [101] to 30-75% [96]. The reoccurrence rate is 25-35 % in older series and 10-20 % in recent series [69]. Despite the lowest rate of recurrence observed in patients after resection, it is not recommended for primary treatment because it leads to significant impairment of limb function [2,10,49,69,78].

PROGNOSTIC FACTORS

Kivioja et al. [49] determined the age of the patient and the surgical margins as prognostic factors of recurrence. Younger patients have a slightly higher risk of recurrence; it decreases every year by about 2 percent. Klenke et al. [70] analyzed the results in 118 patients with GCTB and found that age at diagnosis predicted the probability of recurrence regardless of the stage of the lesion and the aggressiveness of the approach chosen. The higher risk of recurrence in young patients is probably related to more intensive bone turnover [73]. This hypothesis is supported by studies showing that the inhibition of bone turnover with bisphosphonates reduces the risk of recurrence [102]. However, many authors believe that the recurrence rate does not correlate with age [2,10,27,69,71,73,74].

The prognostic significance of cortical destruction and the presence of a soft tissue component is still debatable [2,69,70,78]. Prosser et al. [48] believes that the risk of recurrence correlates with the degree of cortical destruction; it is only 7% in patients with endosteal tumors and 29% in patients with evidence of an extraosseous component. O'Donnell et al. [74] reported that the presence of pathologic fracture is associated with an increased incidence of recurrence. Balke et al. [2] believe that extraosseous component is prognostic of recurrence, giving a fourfold increase in the risk of relapse. In contrast, Errani et al. [69] found no statistically significant difference in recurrence rate and the presence of cortical destruction and a soft tissue component. Wang et al. [67] believe that the cortical destruction and size of the lesion can be objective factors to determine the type of surgical treatment. Klenke et al. [70] indicate that gender, localization, stage of the lesion, the presence of a soft tissue component and a pathological fracture are unrelated to the risk of recurrence. O'Donnell et al. [74] and Errani et al. [69] believe that lesions of the distal radius have a greater tendency to recur.

FOLLOW-UP

After surgery, patients with GCTB require long-term follow-up. Most commonly this tumor recurs within the first 12 to 36 months, rarely after five to six years [8,7,103]. About 70% of recurrences occur during the first 2 years after the operation [2,27,69,76,82]. In the literature there is evidence of recurrence observed after 20 and even 42 years after surgery [104]. Errani et al. [69] and Niu et al. [71] suggest that patients with GCTB should be monitored until the tenth year after surgery. It is assumed that relapses are due to activation of the remaining "dormant" tumor cells [105]. Patients with GCTB should be evaluated for local recurrence and pulmonary metastases at 4-month intervals for the first 2 years and at 6-month intervals thereafter up to 5 years [7,8,103]. The first symptom of recurrence is pain. Follow-up of patients with GCTB is done with periodic radiographs that are compared with the previous ones; this helps to differentiate recurrence from postoperative changes. Bone graft usually undergoes bone remodeling. The combination of osteolysis and cortical expansion is particularly important for differentiation between bone resorption and recurrence [106]. The presence of a soft tissue recurrence may present on conventional radiographs as peripheral calcifications. In cases of recurrence, CT is used to evaluate bone changes and MRI - the eventual soft tissue component. When PMMA is used to pack the cavity, it is important to determine whether the defect has been initially filled completely during surgery, which could otherwise be wrongly interpreted as osteolysis and respectively a relapse [106]. PMMA is not resorbable and its high radiographic density is in sharp contrast with the lower density of the adjacent bone. It should be noted that after curettage and packing with PMMA, an osteolytic zone of about 2 mm around the cement has been observed, caused by the thermal damage of the surrounding bone. This radiolucent zone is surrounded by a thin outer sclerotic rind for about six months [107]. The presence of larger or longerlasting osteolysis or the absence of a sclerotic rind between the cement and the surrounding cancellous bone suggests a recurrence [103,106]. In cases of doubt it is appropriate to obtain a MRI where PMMA has low signal intensity in all sequences and is readily distinguishable from the existing relapse [97,106].

Chest radiographs and CT evaluate the pulmonary metastases [25,26]. Although the prognosis of the metastases, with or without surgical removal, is usually good [25,26] there are reports of lethal outcome due to metastasizing GCTB [99].

RADIOTHERAPY

Although surgery remains the method of first choice in the treatment of GCTB, in some cases with locations in the spine, sacrum or pelvis which hinder surgery the use of adjuvant radiotherapy is appropriate [8,90]. Radiotherapy is also warranted in inoperable cases [4]. Several cases of malignant GCTB after radiotherapy have been described. The use of modern technologies in the field and applying megavoltage radiotherapy techniques reduces the risk of malignant transformation and longer and better local control [108].

Molecular adjuvant therapy in the treatment of GCTB

In recent years a number of studies have demonstrated that the receptor activator of nuclear factor kappa-B ligand (RANKL) plays a key role in the pathogenesis of GCTB. Promising results have been achieved by the neoadjuvant use of Denosumab which inhibits RANKL [109-111]. This therapy induces calcification of the affected soft tissues which allows the extension of the indication for curettage and additional adjuvants [79]. According to Branstetter et al. [112] the neoadjuvant use of Denosumab significantly reduced or eliminated RANKpositive tumor giant cells. Denosumab also reduced the presence of proliferative, dense stromal cells, replacing them with non-proliferative, well differentiated new bone.

REFERENCES

- Wülling M, Engels C, Jesse N, et al. The nature of giant cell tumor of bone. J Cancer Res Clin Oncol 2001;127:467-474.
- 2. Balke M, Schremper L, Gebert C, et al. Giant cell tumor of bone: treatment and outcome of 214 cases. J Cancer Res Clin Oncol 2008;134:969-978.
- 3. Goto T, Kawano H, Akiyama T, et al. Serum acid phosphatase can be a useful tumour marker for giant cell tumour of bone. Arch Orthop Trauma Surg 2009;129:1641-1644.
- Roeder F, Timke C, Zwicker F, et al. Intensity modulated radiotherapy (IMRT) in benign giant cell tumors-a single institution case series and a short review of the literature. Radiat Oncol 2010;5:18.
- 5. Stewart MJ. The histogenesis of myeloid sarcoma. The Lancet 1922;200:1106-1109.
- 6. Danilov AI. Juxta-epiphyseal osteoblastoclastomas in children. Ortop Travmatol Protez 1973;34:27-30.
- Murphey MD, Nomikos GC, Flemming DJ, et al. Imaging of giant cell tumor and giant cell reparative granuloma of bone: radiologic-pathologic correlation. Radiographics 2001;21:1283-1309.
- Szendröi M. Giant-cell tumour of bone. J Bone Joint Surg Br 2004;86:5-12.
- Miller IJ, Blank A, Yin SM, et al. A case of recurrent giant cell tumor of bone with malignant transformation and benign pulmonary metastases. Diagn Pathol 2010;5:62.
- Campanacci M, Baldini N, Boriani S, Sudanese A. Giant-cell tumor of bone. J Bone Joint Surg Am 1987;69:106-114.
- Schajowicz F. Giant-cell tumors of bone (osteoclastoma). A pathological and histochemical study. J Bone Joint Surg Am 1961;43:1-29.
- Kim Y, Nizami S, Goto H, Lee FY. Modern interpretation of giant cell tumor of bone: predominantly osteoclastogenic stromal tumor. Clin Orthop Surg 2012;4:107-116.
- Georgiev GP, Landzhov B, Slavchev S, et al. Localization of matrix metalloproteinase-2 in giant cell tumor of bone. Compt rend Acad bulg Sci 2012;65:1285-1288.
- 14. Cowan RW, Singh G. Giant cell tumor of bone: a basic science perspective. Bone 2013;52:238-246.

- Clohisy DR, Vorlicky L, Oegema TR Jr, et al. Histochemical and immunohistochemical characterization of cells constituting the giant cell tumor of bone. Clin Orthop Relat Res 1993;287:259-265.
- Lindeman JH, Hanemaaijer R, Mulder A, et al. Cathepsin K is the principal protease in giant cell tumor of bone. Am J Pathol 2004;165:593-600.
- Khurana JS, McCarthy EF. Giant cell lesions. In: Khurana, McCarthy EF, Zhang PJ, editors. Essentials in Bone and Soft-Tissue Pathology. 1st ed. New York Dordrecht Heidelberg London: Springer; 2010. pp. 134-137.
- Georgiev GP, Georgiev H, Landzhov B. Ultrastructural study of giant cell tumor of bone. Rp./Orthop. Rheumatol 2012;2-3:13-15.
- 19. Georgiev GP, Landzhov B, Slavchev S, et al. Comparative electron microscopic and immunohistochemical study of stromal cells in giant cell tumor of bone. Scripta Scientifica Medica 2013; 1 suppl 45:19-22.
- 20. Zheng MH, Robbins P, Xu J, et al. The histogenesis of giant cell tumour of bone: a model of interaction between neoplastic cells and osteoclasts. Histol Histopathol 2001;16:297-307.
- Miyamoto N, Higuchi Y, Tajima M, et al. Spindle-shaped cells derived from giant-cell tumor of bone support differentiation of blood monocytes to osteoclast-like cells. J Orthop Res 2000;18:647-654.
- 22. Kumta SM, Huang L, Cheng YY, et al. Expression of VEGF and MMP-9 in giant cell tumor of bone and other osteolytic lesions. Life Sci 2003;73:1427-1436.
- 23. Rabinovich A, Mak IW, Cowan RW, et al. Matrix metalloproteinase activity in the stromal cell of giant cell tumor of bone. Open Bone J 2009;1:46-52.
- 24. Kito M, Moriya H, Mikata A, et al. Establishment of a cell line from a human giant cell tumor of bone. Clin Orthop Relat Res 1993;294:353-360.
- 25. Lausten GS, Jensen PK, Schiødt T, Lund B. Local recurrences in giant cell tumour of bone. Long-term follow up of 31 cases. Int Orthop 1996;20:172-176.
- Masui F, Ushigome S, Fujii K. Giant cell tumor of bone: a clinicopathologic study of prognostic factors. Pathol Int. 1998;48:723-729.
- 27. Turcotte RE, Wunder JS, Isler MH, et al. Giant cell tumor of long bone: a Canadian Sarcoma Group study. Clin Orthop Relat Res 2002;397:248-258.
- Bacchini P, Bertoni F. Giant cell tumor of bone. In: Folpe AL, Inwards CY, editors Bone and soft tissue pathology. 1st ed. Philadelphia: Elsevier Health Sciences; 2010. pp. 401-407.
- 29. McInerney DP, Middlemiss JH. Giant cell tumor of bone. Skeletal Radiol 1978;2:195-204.
- Kransdorf MJ, Sweet DE, Buetow PC, et al. Giant cell tumor in skeletally immature patients. Radiology 1992;184:233-237.
- Larsson SE, Lorentzon R, Boquist L. Giant-cell tumor of bone. A demographic, clinical, and histopathological study of all cases recorded in the Swedish Cancer

Registry for the years 1958 through 1968. J Bone Joint Surg Am 1975;57:167-173.

- 32. Eckardt J, Grogan T. Giant cell tumor of bone. Clin Orthop 1986;204:45-58.
- 33. Manaster BJ, Doyle AJ. Giant cell tumors of bone. Radiol Clin North Am 1993;31:299-323.
- 34. Kumar R, Guinto FC, Madewell JE, et al. Expansile bone lesions of the vertebra. Radiographics 1988;8:749-769.
- Murari TM, Callaghan JJ, Berrey BJ, Sweet DE. Primary benign and malignant osseous neoplasms of the foot. Foot Ankle 1989;10:68-80.
- Patel MR, Desai SS, Gordon SL, et al. Management of skeletal giant cell tumors of the phalanges of the hand. J Hand Surg Am 1987;12:70-77.
- Levine E, DeSmet AA, Neff JR, Martin NL. Scintigraphic evaluation of giant cell tumor of bone. AJR Am J Roentgenol 1984;148:343-348.
- Campanacci M, Giunti A, Olmi R. Giant-cell tumours of bone: a study of 209 cases with long term follow up in 130. Ital J Orthop Traumatol 1975;1:249-277.
- Lee MJ, Sallomi DF, Munk PL, et al. Pictorial review: giant cell tumours of bone. Clin Radiol 1998;53:481-489.
- Hudson TM, Schiebler M, Springfield DS, et al. Radiology of giant cell tumors of bone: computed tomography, arthro-tomography, and scintigraphy. Skeletal Radiol 1984;11:85-95.
- Van Nostrand D, Madewell JE, McNiesh LM, et al. Radionuclide bone scanning in giant cell tumor. J Nucl Med 1986;27:329-338.
- 42. Purohit S, Pardiwala DN. Imaging of giant cell tumor of bone. Indian J Orthop 2007;41:91-96.
- 43. Bertoni F, Bacchini P, Staals EL. Malignancy in giant cell tumor of bone. Cancer 2003;97:2520-2529.
- 44. Mirra JM. Bone tumors. Clinical, radiologic, and pathologic correlations. 1st ed. Philadelphia: Lea & Febiger; 1989.
- 45. Sakkers RJ, van der Heul RO, Kroon HM, et al. Late malignant transformation of a benign giant-cell tumor of bone. A case report. J Bone Joint Surg Am 1997;79:259-262.
- 46. Mori Y, Tsuchiya H, Karita M, et al. Malignant transformation of a giant cell tumor 25 years after initial treatment. Clin Orthop Relat Res 2000;381:185-191.
- 47. Cheng JC, Johnston JO. Giant-cell tumor of bone: prognosis and treatment of pulmonary metastases. Clin Orthop 1997;338:205-214.
- 48. Prosser GH, Baloch KG, Tillman RM, et al. Does curettage without adjuvant therapy provide low recurrence rates in giant-cell tumors of bone? Clin Orthop Relat Res 2005;435:211-218.
- Kivioja AH, Blomqvist C, Hietaniemi K, et al. Cement is recommended in intralesional surgery of giant cell tumors: A Scandinavian Sarcoma Group study of 294

patients followed for a median time of 5 years. Acta Orthop 2008;79:86-93.

- 50. Lewis JJ, Healey JH, Huvos AG, Burt M. Benign giant-cell tumor of bone with metastasis to mediastinal lymph nodes. A case report of resection facilitated with use of steroids. J Bone Joint Surg Am 1996;78:106-110.
- 51. Takanami I, Takeuchi K, Naruke M, Kodaira S. Aggressive surgery for treating a pulmonary metastasis of a benign giant cell tumor of the bone: results in four cases. J Thorac Cardiovasc Surg 1998;116:649-651.
- 52. Goldenberg RR, Campbell CJ, Bonfiglio M. Giant-cell tumor of bone. An analysis of two hundred and eighteen cases. J Bone Joint Surg Am 1970;52:619-664.
- 53. Rock MG, Pritchard DJ, Unni KK. Metastases from histologically benign giant-cell tumor of bone. J Bone Joint Surg Am 1984;66:269-274.
- 54. Bertoni F, Present D, Enneking WF. Giant-cell tumour of bone with pulmonary metastases. J Bone Joint Surg Am 1985;67:890-900.
- 55. Sanerkin NG. Malignancy, aggressiveness, and recurrence in giant cell tumor of bone. Cancer 1980;46:1641-1649.
- 56. Maloney WF, Vangham LM, Jones HH, et al. Benign metastasizing giant-cell tumor of bone: report of three cases and review of the literature. Clin Orthop 1989;243:208-215.
- Rock MG, Sim FH, Unni KK, et al. Secondary malignant giant-cell tumor of bone. Clinicopathological assessment of nineteen patients. J Bone Joint Surg Am 1986;68:1073-1079.
- Tubbs WS, Brown LR, Beabout JW, et al. Benign giant-cell tumor of bone with pulmonary metastases: clinical findings and radiological appearance of metastases of 13 cases. AJR Am J Roentgenol 1992;158:331-334.
- 59. Schoedel KE, Greco MA, Stetler-Stevenson WG, et al. Expression of metalloproteinases and tissue inhibitors of metalloproteinases in giant cell tumor of bone: an immunohistochemical study with clinical correlation. Hum Pathol 1996;27:1144-1148.
- 60. Gamberi G, Benassi MS, Bohling T, et al. Prognostic relevance of Cmyc gene expression in giant-cell tumor of bone. J Orthop Res 1998;16:1-7.
- Kay RM, Eckhardt JJ, Seeger LL, et al. Pulmonary metastasis of benign giant cell tumor of bone: six histologically confirmed cases, including one of spontaneous regression. Clin Orthop 1994;302:219-230.
- 62. Leggon RE, Zlotecki R, Reith J, Scarborough MT. Giant cell tumor of the pelvis and sacrum: 17 cases and analysis of the literature. Clin Orthop Relat Res 2004;423:196-207.
- Hoch B, Inwards C, Sundaram M, Rosenberg AE. Multicentric giant cell tumor of bone. Clinicopathologic analysis of thirty cases. J Bone Joint Surg Am 2006;88:1998-2008.

- 64. Wirbel R, Blümler F, Lommel D, et al. Multicentric giant cell tumor of bone: synchronous and metachronous presentation. Case Rep Orthop 2013;2013:756723.
- 65. Dhillon MS, Prasad P. Multicentric giant cell tumor of bone. Acta Orthop Belg 2007;73:289-299.
- Bandyopadhyay R, Biswas S, Bandyopadhyay SK, Ray MM. Synchronous multicentric giant cell tumor. J Cancer Res Ther 2010;6:106-108.
- 67. Wang H, Wan N, Hu Y. Giant cell tumour of bone: A new evaluating system is necessary. Int Orthop 2012;36:2521-2527.
- 68. Enneking WF. Musculoskeletal tumor surgery. New York: Churchill Livingstone, 1983.
- 69. Errani C, Ruggieri P, Asenzio MA, et al. Giant cell tumor of the extremity: A review of 349 cases from a single institution. Cancer Treat Rev 2010;36:1-7.
- Klenke FM, Wenger DE, Inwards CY, et al. Giant cell tumor of bone: risk factors for recurrence. Clin Orthop Relat Res 2011;469:591-599.
- Niu X, Zhang Q, Hao L, et al. Giant cell tumor of the extremity: retrospective analysis of 621 Chinese patients from one institution. J Bone Joint Surg Am 2012;94:461-467.
- Rock M. Curettage of giant cell tumor of bone: Factors influencing local recurrences and metastasis. Chir Organi Mov 1990;75:204-205.
- 73. Rooney RJ, Asirvatham R, Lifeso RM, et al. Giant cell tumour of bone. A surgical approach to grade III tumours. Int Orthop 1993;17:87-92.
- 74. O'Donnell RJ, Springfield DS, Motwani HK, et al. Recurrence of giant-cell tumors of the long bones after curettage and packing with cement. J Bone Joint Surg Am 1994;76:1827-1833.
- Blackley HR, Wunder JS, Davis AM, et al. Treatment of giant-cell tumors of long bones with curettage and bone-grafting. J Bone Joint Surg Am 1999;81:811-820.
- Malek F, Krueger P, Hatmi ZN, et al. Local control of long bone giant cell tumour using curettage, burring and bone grafting without adjuvant therapy. Int Orthop 2006;30:495-498.
- 77. Malawer MM, Bickels J, Meller I, et al. Cryosurgery in the treatment of giant cell tumor. A long-term followup study. Clin Orthop Relat Res 1999;359:176-188.
- Becker WT, Dohle J, Bernd L, et al. Local recurrence of giant cell tumor of bone after intralesional treatment with and without adjuvant therapy. J Bone Joint Surg Am 2008;90:1060-1067.
- 79. Van der Heijden L, Dijkstra PD, Campanacci DA, et al. Giant Cell tumor with pathologic fracture: should we curette or resect? Clin Orthop Relat Res 2013;471:820-829.
- Richardson MJ, Dickinson IC. Giant cell tumour of bone. Bull Hosp Jt Dis 1998;57:6-10.
- 81. Algawahmed H, Turcotte R, Farrokhyar F, Ghert M. High-Speed Burring with and without the Use of Sur-

gical Adjuvants in the Intralesional Management of Giant Cell Tumor of Bone: A Systematic Review and Meta-Analysis. Sarcoma. 2010;2010.

- Vult von Steyern F, Bauer HC, Trovik C, et al. Treatment of local recurrences of giant cell tumour in long bones after curettage and cementing. A Scandinavian Sarcoma Group study. J Bone Joint Surg Br 2006;88:531-535.
- Van der Heijden L, van de Sande MA, Dijkstra PD. Soft tissue extension increases the risk of local recurrence after curettage with adjuvants for giant-cell tumor of the long bones. Acta Orthop 2012;83:401-405.
- Ihara K, Doi K, Sakai K, et al. Vascularized fibular graft after excision of giant cell tumor of the distal radius. A case report. Clin Orthop Relat Res 1999;359:189-196.
- 85. Ben Amor H, Zouari M, Karray S, et al. Giant cell tumors of the distal end of the radius treated by resection-arthrodesis. Acta Orthop Belg 1998;64:41-46.
- Matev B, Georgiev H, Georgiev GP. Giant cell tumor of the fourth metacarpal: case report and literature review. J Radiother Med Oncol 2012;18:73-77.
- Georgiev GP, Slavchev SA. Giant cell tumor of the distal tibia: report of a rare case. J Clin Exp Invest 2013;4:512-516.
- Yang Q, L Wang, Yang Z, et al. Soft tissue recurrence of giant cell tumor of bone: A report of two cases and literature review. Chin Ger J Clin Oncol 2009;8:642-646.
- 89. Xu S, Yu X, Xu M, Fu Z. Inactivated autograft-prosthesis composite have a role for grade III giant cell tumor of bone around the knee. BMC Musculoskelet Disord 2013;14:319.
- 90. Ozaki T, Liljenqvist U, Halm H, et al. Giant cell tumor of the spine. Clin Orthop Relat Res 2002;401:194-201.
- 91. Deheshi BM, Jaffer SN, Griffin AM, et al. Joint salvage for pathologic fracture of giant cell tumor of the lower extremity. Clin Orthop Relat Res 2007;459:96-104.
- 92. Dreinhöfer KE, Rydholm A, Bauer HC, Kreicbergs A. Giant-cell tumours with fracture at diagnosis. Curettage and acrylic cementing in ten cases. J Bone Joint Surg Br 1995;77:189-193.
- 93. Lewis VO, Wei A, Mendoza T, et al. Argon beam coagulation as an adjuvant for local control of giant cell tumor. Clin Orthop Relat Res 2007;454:192-197.
- 94. Lackman RD, Hosalkar HS, Ogilvie CM, et al. Intralesional curettage for grades II and III giant cell tumors of bone. Clin Orthop Relat Res 2005;438:123-127.
- 95. Sakayama K, Sugawara Y, Kidani T, et al. Diagnostic and therapeutic problems of giant cell tumor in the proximal femur. Arch Orthop Trauma Surg 2007;127:867-872.
- Waldram MA, Sneath RS. Is bone graft necessary? Analysis of twenty cases of giant cell tumour of bone treated by curettage without graft. Int Orthop 1990;14:129-133.

- 97. Balke M, Ahrens H, Streitbuerger A, et al. Treatment options for recurrent giant cell tumors of bone. J Cancer Res Clin Oncol 2009;135:149-158.
- Anract P, De Pinieux G, Cottias P, et al. Malignant giant-cell tumours of bone. Clinico-pathological types and prognosis: a review of 29 cases. Int Orthop 1998;22:19-26.
- Leichtle CI, Leichtle UG, Gärtner V, et al. Multiple skeletal metastases from a giant cell tumour of the distal fibula with fatal outcome. J Bone Joint Surg Br 2006;88:396-399.
- 100. Pals SD, Wilkins RM. Giant cell tumor of bone treated by curettage, cementation, and bone grafting. Orthopedics 1992;15:703-708.
- 101. Labs K, Perka C, Schmidt RG. Treatment of stages 2 and 3 giant-cell tumor. Arch Orthop Trauma Surg 2001;121:83-86.
- 102. Tse LF, Wong KC, Kumta SM, et al. Bisphosphonates reduce local recurrence in extremity giant cell tumor of bone: a case-control study. Bone 2008;42:68-73.
- 103. Remedios D, Saifuddin A, Pringle J. Radiological and clinical recurrence of giant-cell tumour of bone after the use of cement. J Bone Joint Surg Br 1997;79:26-30.
- 104. Jackson K, Key C, Fontaine M, Pope R. Recurrence of a giant cell tumor of the hand after 42 years: case report. J Hand Surg Am 2012;37:783-786.
- 105. Zhen W, Yaotian H, Songjian L, et al. Giant-cell tumour of bone. The long-term results of treatment by curettage and bone graft. J Bone Joint Surg Br 2004;86:212-216.
- 106. Costelloe CM, Kumar R, Yasko AW, et al. Imaging characteristics of locally recurrent tumors of bone. AJR Am J Roentgenol 2007;188:855-863.
- Pettersson H, Rydholm A, Persson B. Early radiologic detection of local recurrence after curettage and acrylic cementation of giant cell tumours. Eur J Radiol 1986;6:1-4.
- 108. Chakravarti A, Spiro IJ, Hug EB, et al. Megavoltage radiation therapy for axial and inoperable giant-cell tumor of bone. J Bone Joint Surg Am 1999;81:1566-1573.
- 109. Kostenuik PJ, Nguyen HQ, McCabe J, et al. Denosumab, a fully human monoclonal antibody to RANKL, inhibits bone resorption and increases BMD in knock-in mice that express chimeric (murine/human) RANKL. J Bone Miner Res 2009;24:182-195.
- 110. Thomas D, Henshaw R, Skubitz K, et al. Denosumab in patients with giant-cell tumour of bone: an open-label, phase 2 study. Lancet Oncol 2010;11:275-280.
- 111. Thomas DM. RANKL, denosumab, and giant cell tumor of bone. Curr Opin Oncol 2012;24:397-403.
- 112. Branstetter DG, Nelson SD, Manivel JC, et al. Denosumab induces tumor reduction and bone formation in patients with giant-cell tumor of bone. Clin Cancer Res 2012;18:4415-4424.